

MUCOCELE OF THE APPENDIX: CASE REPORT AND REVIEW OF LITERATURE

M. Faure¹, R. Salgado^{1,2}, B. Op de Beeck¹, P. Bellinck², J.-L. Termote², P.M. Parizel¹

Mucocele of the appendix is a descriptive term of a distended, mucus-filled appendix caused by various conditions, both benign and malignant. Computed tomography is the imaging modality of choice. Correct pre-operative diagnosis is important because of the possibility of peroperative rupture and subsequent development of pseudomyxoma peritonei. It is the task of the radiologist to alert the clinician and surgeon to the presence of this entity, the potential associated complications and possible signs of malignancy.

Key-word: Appendix, CT.

Case report

A 48-year-old man presented with abdominal pain and a small umbilical hernia. Because of the disproportional intensity of the associated abdominal complaints with regard to the size of the hernia, a computed tomography (CT) was performed.

The contrast-enhanced CT examination demonstrated a cystic, oval-shaped, thin-walled structure in the right lower quadrant (Fig. 1A) in continuity with the caecum. The wall contained punctate calcifications (Fig. 1B). There was no surrounding inflammation or abscess formation. Based on the radiological findings, an initial diagnosis of a mucocele was made. An elective appendectomy was performed a few weeks later, during which the small umbilical hernia was also repaired. After resection, the diagnosis of a mucinous cystadenoma of the appendix was confirmed on pathological examination (Fig. 2).

Review of literature

Epidemiology and classification

A mucocele of the appendix is a rather rare entity, seen in only 0,2-0,3% of appendectomy specimens (1-3). Initially a female predominance was reported, although this has not been confirmed in more recent literature (4). It is commonly encountered in patients between 50 and 70 years-of-age with a mean age of 55 (3, 5).

Mucocele of the appendix is not a true histopathological entity. It is a macroscopical descriptive term for a distended and mucus-filled appendix of variable etiology, and is generally divided into four histological groups (6) (Table I).

The first group consists of a simple retention cyst secondary to proximal occlusion of the appendix by e.g. a fecalith or scar tissue from previous inflammation, or in rare cases due to endometriosis (24). With rising pressure, degenerative changes in the appendiceal mucosa consecutively develop. This type of mucocele is usually smaller than 2cm in diameter (3, 7). The second group, called mucosal hyperplasia, has the same features as hyperplastic colon polyps. Benign mucinous cystadenomas form the third group. Finally, the fourth group encompasses the malignant mucinous cystadenocarcinomas, characterized by glandular stromal invasion and/or tumor cells in peritoneal implants i.e. pseudomyxoma peritonei.

In concordance with this classification, the course and prognosis of an appendiceal mucocele varies with the histological subtype (4-6, 8).

Clinical presentation and treatment options

The clinical manifestation is often non-specific, mostly presenting with

vague pain and tenderness in the right lower quadrant. An abdominal mass is sometimes palpable. Nevertheless, an appendiceal mucocele is

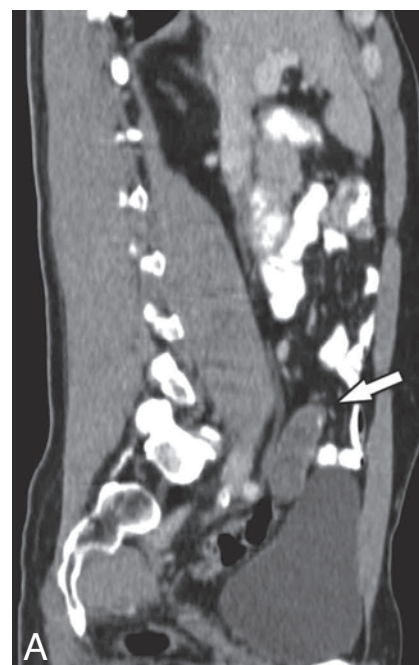

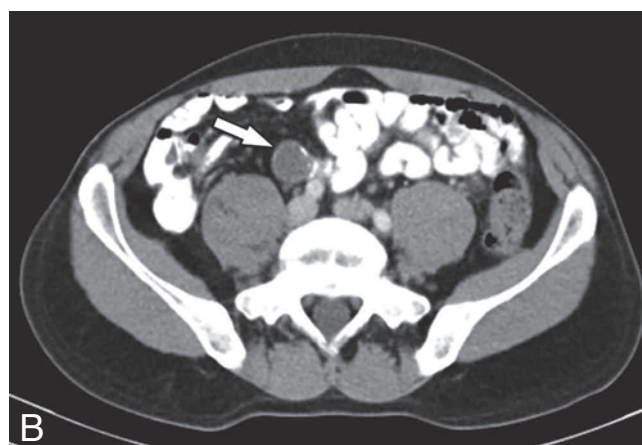

Fig. 1. — Sagittal (A) and axial (B) CT scan shows a cystic, oval-shaped mass in the right lower quadrant with punctate calcification in the wall of the lesion.

From: 1. Department of Radiology, UZ Antwerpen, Antwerp, 2. Department of Radiology, H.-Hartziekenhuis, Lier, Belgium.

Address for correspondence: Dr M. Faure, Department of Radiology, UZ Antwerpen, Wilrijkstraat 10, 2650 Edegem, Belgium. E-mail: marguerite_faure@hotmail.com



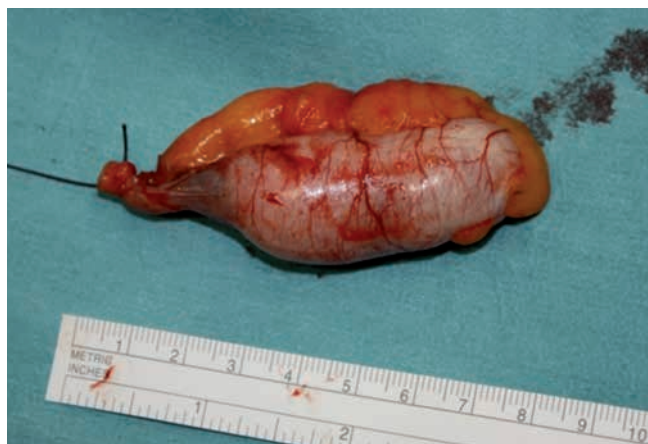

Fig. 2. — Photograph of the resected specimen.

often an incidental finding, with up to 25% of patients experiencing no related symptoms. When symptoms occur, they may be caused by complications like bowel obstruction, torsion or ureteral obstruction (3, 5, 6, 8).

Since imaging studies cannot reliably differentiate between benign and malignant mucocoeles, surgery with complete resection is the treatment of choice. Furthermore, a neoplastic mucocoele has the potential to rupture. Standard appendectomy is sufficient for retention cysts, mucosal hyperplasia and cystadenoma. In cystadenocarcinoma, choice of treatment depends on the extent of disease. If no mesenteric or adjacent organ involvement is present, standard appendectomy with resection of the appendiceal mesentery appears to be adequate (9). A right hemicolectomy is required in complicated mucocoeles which involve the terminal ileum or caecum.

Imaging findings

The pre-operative radiological diagnosis of an appendiceal mucocoele has important clinical consequences. The surgeon must be warned of the possibility of this pathological entity, since there is always a risk of rupture during surgery with subsequent evolution to a pseudomyxoma peritonei. Second, the risk of potential malignancy must always be assessed, especially in older people.

While different imaging techniques can visualize an appendiceal mucocoele, it is particularly computed tomography (CT) and ultrasound which have the best diagnostic value (4, 10).

Currently, CT is the modality of choice for evaluating an appendiceal

mucocoele. The typical appearance is a well-circumscribed mass with a smooth thin wall, with or without mural calcifications located in the right lower quadrant (Fig. 3) (26). However, Kim et al (4) reported that the wall can have a variable thickness with many mucocoeles having a thick wall, regardless of their etiology. The density of the mass may also vary, depending on the amount of contained mucin. Mostly it has a low, cystic (water) density, although a higher soft-tissue attenuation is also possible. An important feature is the usual lack of periappendiceal inflammation or abscess (10).

CT is a good technique for demonstrating the anatomic relationship between the mass and the adjacent structures. To adequately determine its anatomic localization, adequate opacification of the terminal ileum and caecum can be necessary.

Finally, CT is the best available modality for detecting mural calcifications, which may be punctuate or curvilinear. The presence of these calcifications is very typical for a mucocoele. Nevertheless, calcifications may be absent in up to 50% of cases, making the diagnosis less straightforward (1, 7, 11). Furthermore, the diagnosis may be further compromised in large mucocoeles where it may be difficult to determine the exact anatomic relationship with the caecum (12).

Some authors have suggested that ultrasound (US) can be more useful in making the diagnosis of mucocoele (12, 13). US typically shows an oval-shaped cystic mass with or without acoustic shadowing, depending on the presence of mural calcifications. The internal echotexture may be variable, with internal consistency varying from water-like

Table I. — Histological division of mucocoele of the appendix.

Simple retention cyst	18%
Mucosal hyperplasia	20%
Mucinous cystadenoma	52%
Mucinous cystadenocarcinoma	10%

to gelatinous (1, 4). This, content may be layered, causing the 'onion skin' sign that represents the concentric pattern of mucoid material in the lesion (11, 12, 13). Similar to CT, an important feature is the lack of inflammation, with no wall thickening (> 6 mm) as seen in acute appendicitis. The wall typically has a layered appearance with an echogenic inner layer and a hypoechogenic outer layer (4, 10).

While only rarely requested, magnetic resonance imaging (MRI) can also demonstrate a cystic mass like CT or US. Given its nature, it is less suited than CT for detecting calcifications. The signal intensity of the mass depends on its content. A high fluid content will lead to a high signal intensity on T2-weighted images (T2WI), with a low signal intensity on T1-weighted images (T1WI). However, if the mass has a high mucin content it will present with a high signal on both T2WI and T1WI (7, 14).

Barium enema can show indirect signs of a mucocoele such as an impression on the caecum, but it can not demonstrate the mucocoele itself nor its extent (1, 10). It is in practice never used for this indication.

Although there is incidental mentioning of the use of virtual colonoscopy in diagnosis of mucocoele, at this time there is no large scale evidence to warrant the routine use of this technique in the evaluation of mucocoele (27). There are only a few references in the literature regarding the potential use of ¹⁸F-fluorodeoxyglucose positron emission tomography/computerized tomography (FDG PET/CT) to detect underlying malignancy in mucocoeles. These show that PET has a rather low sensitivity in detecting underlying malignancy and has limited use in the evaluation of appendiceal carcinomas (28, 29).

While there are no pathognomonic signs that can differentiate between a cystadenoma and a cystadenocarcinoma, some radiological features may suggest malignancy. Solid mural wall nodules which enhance after intravenous contrast administration and presence of internal papillary vegetations are suspected signs for a

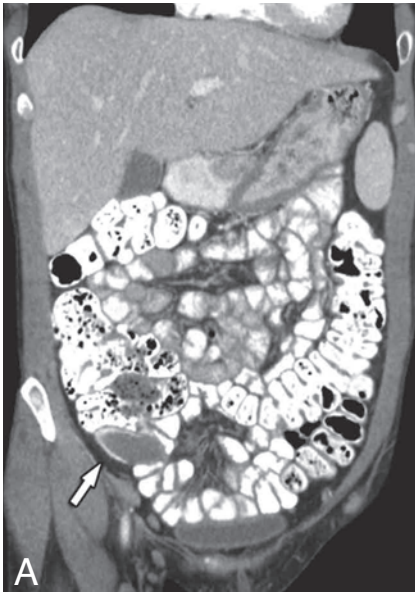

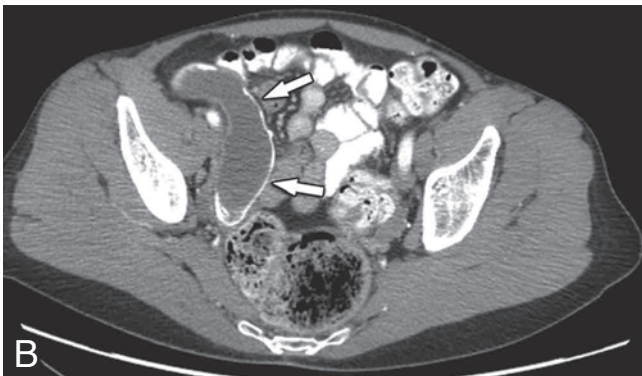

Fig. 3. — Coronal (A) and axial (B) CT scan shows the typical appearance of an appendiceal mucocoele with cystic content and mural calcifications.

mucinous cystadenocarcinoma (4, 15, 16). Furthermore, mesenteric infiltration, peritoneal implants with or without omental cakes, and ascites are also signs that suggest a malignant origin (Fig. 4).

Myxoglobulosis is a rare variant of mucocoele where the appendix is filled with translucent spheres. These spheres may calcify, which makes them visible on plain films and CT scans. It is believed that they are derivatives of granulation tissue from the wall of the mucocoele that loosen, necrotize and may calcify (1, 17).

Complications of mucocoele

It is important to recognize that complications may be the first manifestation of an appendiceal mucocoele. It is an infrequent cause of bowel obstruction in adults due to an intussusception or a volvulus. This gives typical imaging findings with a cystic mass as leading point, with associated mesenteric and obstructive

signs (Fig. 5). Furthermore, it can also present as an acute appendicitis due to torsion or cause genito-urinary symptoms as a result of ureteral obstruction or bladder compression. Mucocoeles, both benign and malignant, can be complicated by a superimposed infection, which causes gas bubbles or an air-fluid level within the mass (5, 6, 7, 18, 25).

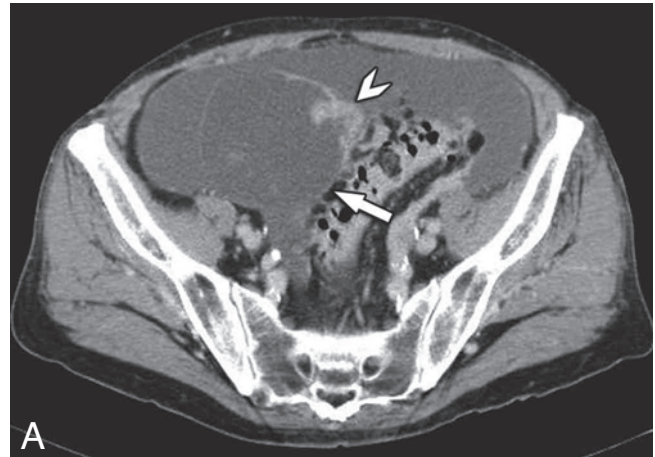

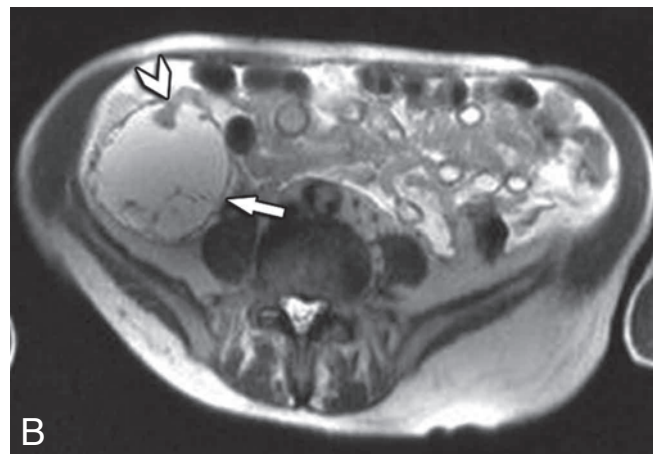

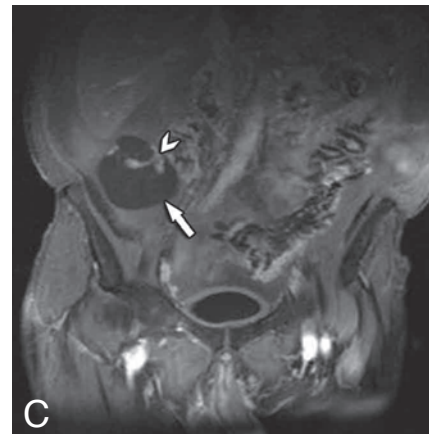

Fig. 4. — Axial CT scan (A), axial MR T2 HASTE (B) and coronal MR T1 GRE (C) with gadolinium from a 75-year-old man with a mucinous cystadenocarcinoma (white arrows) show internal septations, a papillary projection and irregular mural wall thickening (white arrowheads).

Pseudomyxoma peritonei is a complex and confusing entity. It is defined by the presence of mucine and debris in the peritoneal cavity (1, 5, 10, 15, 19, 20). First it was thought only to be present in malignant mucocoele (21), but more recently two different categories were defined (1, 19). The first group refers to disseminated peritoneal adenomucinosis

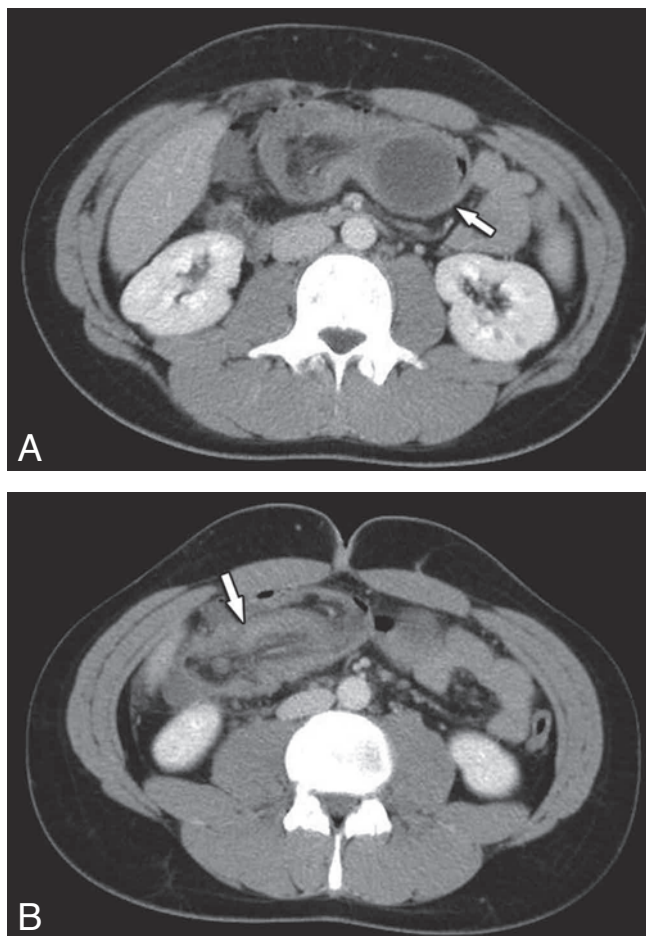

Fig. 5. — Axial CT scan in a 26-year-old male with appendiceal mucocoele (A) presenting as an intussusception, note the mesenteric vessels and fat in the lumen of the colon (B).

implants caused by a localized rupture of a benign mucocoele. It has an uneventful clinical course, and is thought to occur in approximately 20% of benign mucinous cystadenomas.

The second group, called peritoneal mucinous carcinomatosis, is characterized by diffuse mucinous implants on the peritoneal surfaces and mucus accumulation within the peritoneal cavity. This is caused by mucinous adenocarcinoma, with a poor prognosis and no reported 5-year survival rate (5). Recurrent mucinous ascites with intestinal obstruction is the major cause of morbidity (1).

CT-scan shows scalloping of liver, spleen and mesentery, corresponding to the peritoneal implants (1, 10). Ascites is of low-attenuation or slightly higher in density than a transudative (5-20 HU) ascites due to mucinous material. Mucinous nodules may be seen and may calcify, usually in a rim-like fashion. MRI can also demonstrate pseudomyxoma peritonei. T2WI give optimal contrast

differentiation with normal tissue. T1WI after intravenous contrast administration is useful for the evaluation of visceral invasion (Fig. 6).

Pseudomyxoma peritonei, with similar findings, can also be caused by primary ovarian processes (15, 19). In patients with pseudomyxoma peritonei from ovarian cystadenocarcinoma, a mucinous neoplasm of the appendix is nearly always pres-

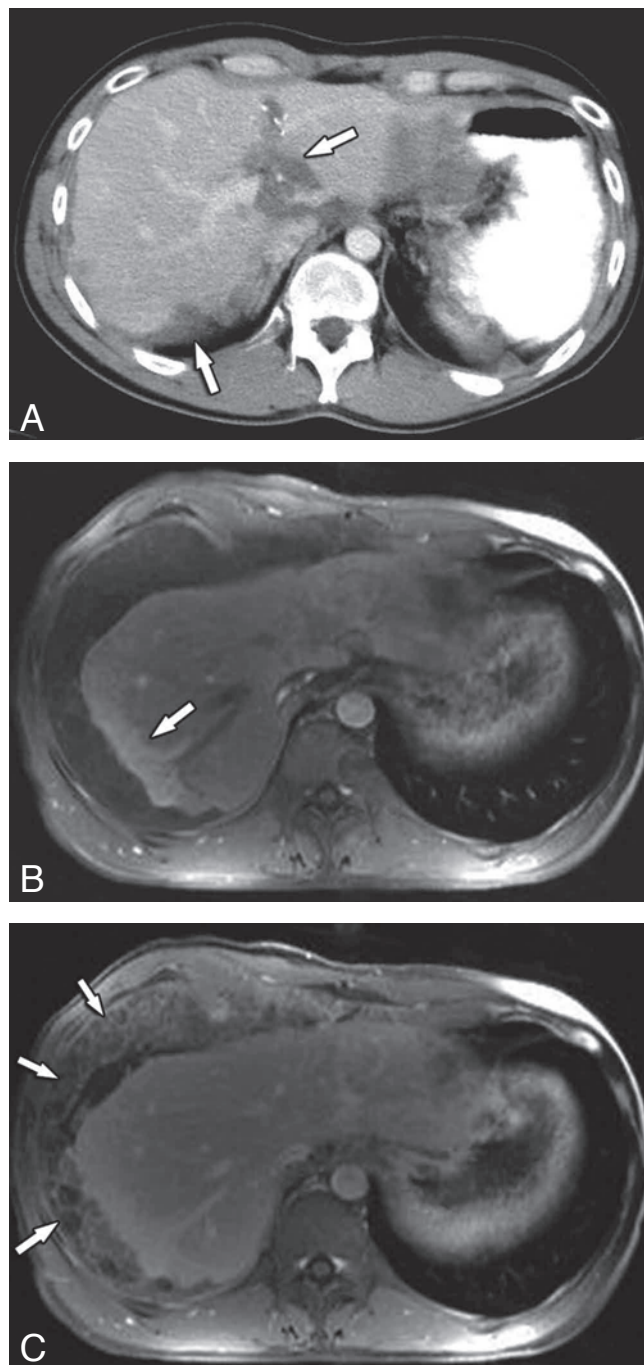

Fig. 6. — Axial contrast-enhanced CT scan (A) and MR GRE T1 +Gd early (B) and delayed (C) phase from a 40-year-old male with pseudomyxoma peritonei: scalloping of the liver with secondary perfusion defects and calcified implants at the falciform ligament.

ent. Whether this are two primary processes or whether the ovarian tumour is secondary to the appendiceal one remains controversial, with some studies (3, 15) reporting concomitant presence of appendiceal adenoma-type mucocoele and ovarian mucinous cystadenoma. Careful examination of the ovaries in women with appendiceal mucocoele is therefore recommended.

Table II. – Differential diagnosis.

Intraperitoneal lesions	Retroperitoneal lesions
ovarian cysts and tumours enteric duplication cysts mesenteric and omental cysts mesenteric hematoma or tumours abdominal abscesses	inflammation, tumours and haemorrhages lymphocele renal cysts pancreatic pseudocysts

Treatment consists of surgical debulking. Complete surgical tumor removal combined with intraoperative heated chemotherapy during surgery, followed by postoperative intraperitoneal chemotherapy (Sugarbaker technique) may improve symptom-free survival (23).

Finally, while some studies mention an association of roughly 20% between colonic adenocarcinoma and appendiceal mucocoele due to adenoma (8, 22)], this is not universally accepted (15).

Differential diagnosis

The differential diagnosis of an appendiceal mucocoele is broad and includes both intra- and retroperitoneal lesions (2) (Table II).

Conclusion

An appendiceal mucocoele is a descriptive term of a distended, mucus-filled appendix caused by various conditions, both benign and malignant. Correct pre-operative diagnosis is important because among others the possibility of peroperative rupture and subsequent development of pseudomyxoma peritonei. It is the task of the radiologist to alert the clinician and surgeon to the presence of this entity, the potential associated complications and possible signs of malignancy.

References

- Dachman A., Lichtenstein J., Friedman A.: Mucocoele of the appendix and pseudomyxoma peritonei. *AJR*, 1985, 144: 923-929.
- Horgan J.G., Chow P.P., Richter J.O., et al.: CT and sonography in the recognition of mucocoele of the appendix. *AJR*, 1984, 143: 959-962.
- Aho A.J., Heinonen R., Lauren P.: Benign and malignant mucocoele of the appendix. *Acta Chir Scand*, 1973, 139: 392-400.
- Kim S.H., Lim H.K., Lee W.J., Lim J.H., Byun J.Y.: Mucocoele of the appendix: ultrasonographic and CT findings. *Abdom Imaging*, 1998, 23: 292-296.
- Landen S., Bertrand C., Maddern G.J., et al.: Appendiceal mucocoeles and pseudomyxoma peritonei. *Surg Gynecol Obstet*, 1992, 175: 401.
- Isaacs K.L., Warshauer D.M.: Mucocoele of the appendix: computed tomographic, endoscopic, and pathologic correlation. *Am J Gastroenterol*, 1992, 87: 787-789.
- Pickhardt P.F., Levy A.D., Rohrmann C.A., Kende A.I.: Primary neoplasms of the appendix: radiologic spectrum of disease with pathologic correlation. *Radiographics*, 2003, 23: 645-662.
- Higa E., Rosai J., Pizzimbono C.A., et al.: Mucosal hyperplasia, mucinous cystadenoma, and mucinous cystadenocarcinoma of the appendix: a re-evaluation of appendiceal mucocoele. *Cancer*, 1973, 32: 1525-1541.
- Soweid A.M., Clarkston W.K., Andrus C.H., Janney C.G.: Diagnosis and management of appendiceal mucocoeles. *Dig Dis*, 1998, 16: 183-186.
- Madwed D., Mindelzun R., Jeffrey R.B. Jr.: Mucocoele of the appendix: imaging findings. *Am J Roentgenol*, 1992, 159: 69-72.
- Attarde V., Patil P., et al.: Sonographic appearance of a giant appendicular mucocoele. *J Clin Ultrasound*, 2011, 39: 290-292.
- Francica G., Lapicciarella G., Giardiello C., et al.: Giant mucocoele of the appendix: clinical and imaging findings in 3 cases. *J Ultrasound Med*, 2006, 25: 643-648.
- Caspi B., Cassif E., Auslender R., et al.: The onion skin sign: a specific sonographic marker of appendiceal mucocoele. *J Ultrasound Med*, 2004, 23: 117-121.
- Koga H., Aoyagi K., Honda H., Fujishima M.: Appendiceal mucocoele: sonographic and MR imaging findings. *Am J Roentgenol*, 1995, 165: 1552.
- Zissin R., Gayer G., Kots E., Apter S., Peri M., Sharipo-Feinberg M.: Imaging of mucocoele of the appendix with emphasis on the CT findings: a report of 10 cases. *Clin Radiol*, 1999, 54: 826-832.
- Lim H.K., Lee W.J., Kim S.H., Kim B., Cho J.M., Byun J.Y.: Primary mucinous cystadenocarcinoma of the appendix: CT findings. *Am J Roentgenol*, 1999, 173: 1071-1074.
- Gonzalez J.E., Hann S.E., Trujillo Y.P.: Myxoglobulosis of the appendix. *Am J Surg Pathol*, 1988, 12: 962-966.
- Mourad F.H., Hussein M., Bahlawan M., et al.: Intestinal obstruction secondary to appendiceal mucocoele. *Dig Dis Sci*, 1999, 44: 1594-1599.
- Ronnet B.M., Zahn C.M., Kurman R.J., Kass M.E., Sugarbaker P.H., Shmookler B.M.: Disseminated peritoneal adenomucinosis and peritoneal mucinous carcinomatosis. *Am J Surg Pathol*, 1995, 19: 1390-408.
- Hinson F.L., Ambrose N.S.: Pseudomyxoma peritonei. *Br J Surg*, 1998, 85: 1332-1339.
- Woodruff R., McDonald J.R.: Benign and malignant cystic tumors of the appendix. *Surg Gynecol Obstet*, 1940, 71: 750-755.
- Wolff M., Ahmed N.: Epithelial neoplasms of the vermiform appendix (exclusive of carcinoid). *Cancer*, 1976, 37: 2511-2522.
- Sugarbaker P.H., Jablonski K.A.: Prognostic features of 51 colorectal and 130 appendiceal cancer patients with peritoneal carcinomatosis treated by cytoreductive surgery and intraperitoneal chemotherapy. *Ann Surg*, 1995, 221: 124-32.
- Tsuda M., et al.: Mucocoele of the appendix due to endometriosis: A rare case report. *World J Gastroenterol*, 2013, 30: 5021-4.
- Naraynsingh V., Hariharan S., Sammy I.: Cecal volvulus and mucocoele of the appendix. *Acta Gastroenterol Latinoam*, 2010, 40: 354-6.
- Koktener A., Akin K., Kosehan D., Dener C.: Primary appendiceal tumors: clinical imaging and pathological findings. Report of four cases. *JBR-BTR*, 2011, 94: 63-5.
- Lange N., Barlow D., Long J.: Mucocoele of the appendix on screening CT colonography: a case report. *Abdom Imaging*, 2008, 33: 267-9.
- Purandare N.C., et al.: Use of FDG/PET CT to diagnose malignancy as the cause of mucocoele of the appendix. *Indian J Gastroenterol*, 2013.
- Rohani P., et al.: Use of FDG-PET Imaging for Patients with Disseminated Cancer of the Appendix. *Am Surg*, 2010, 76: 1338-44.